# Tympanometriekurven



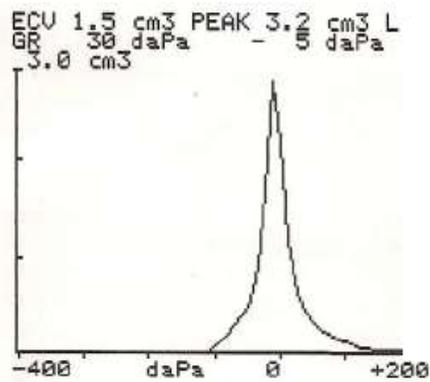

normales Tymp



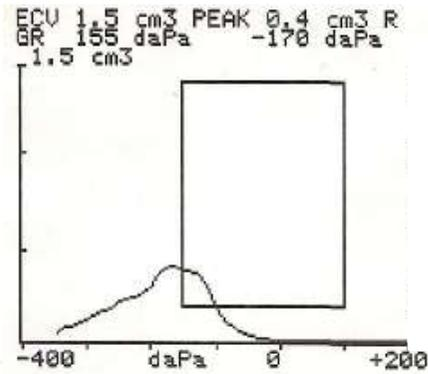

Tubenbelüftungsstörung



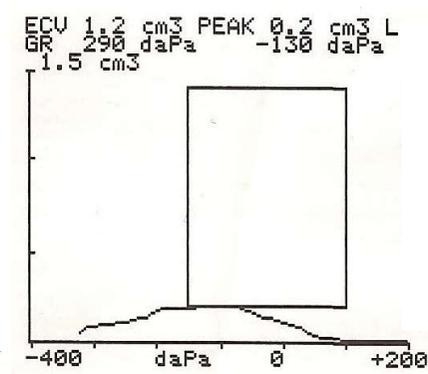

beginnender  
Paukenerguss



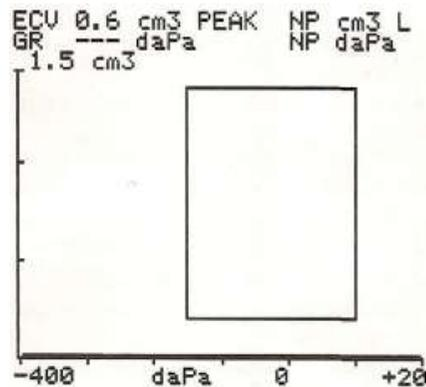

ausgeprägter  
Paukenerguss

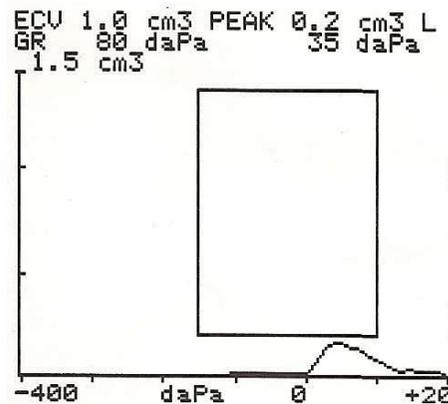

nach Valsalva

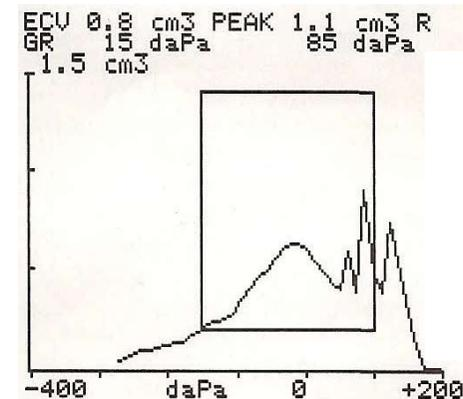

nach Schlucken

# Tympanometrie und Stapediusreflexe



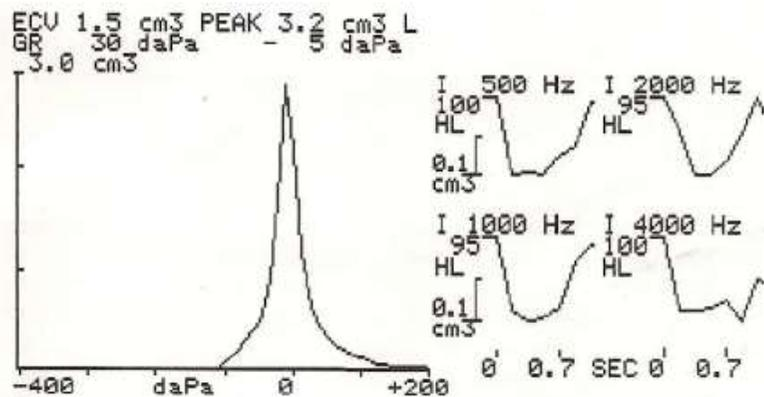

normales Tymp und Reflexe



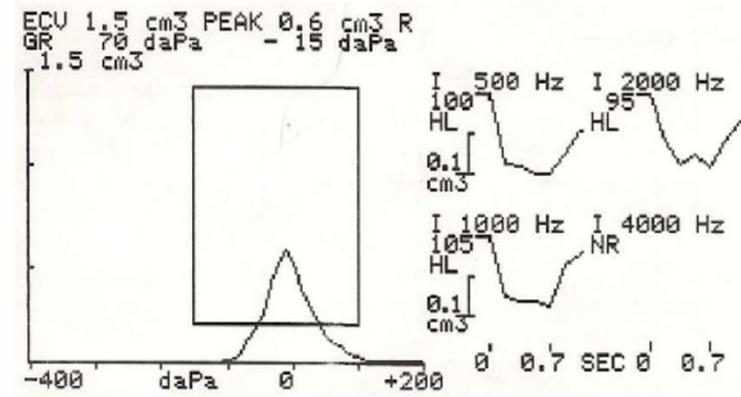

NR => no reflex bei 4000 Hz



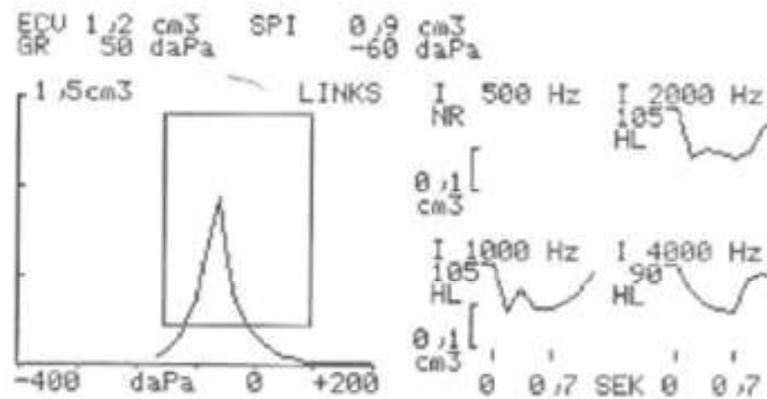

Tieftonverlust bei MM



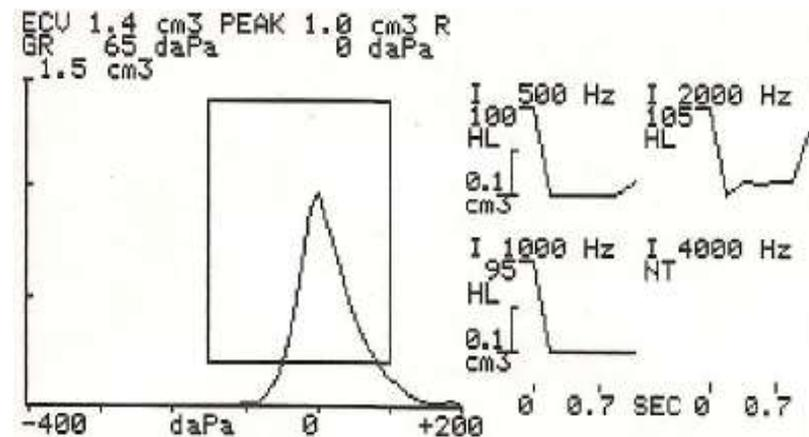

NT => no Test bei 4000 Hz